Pig Anatomy

Anatomía del Cerdo



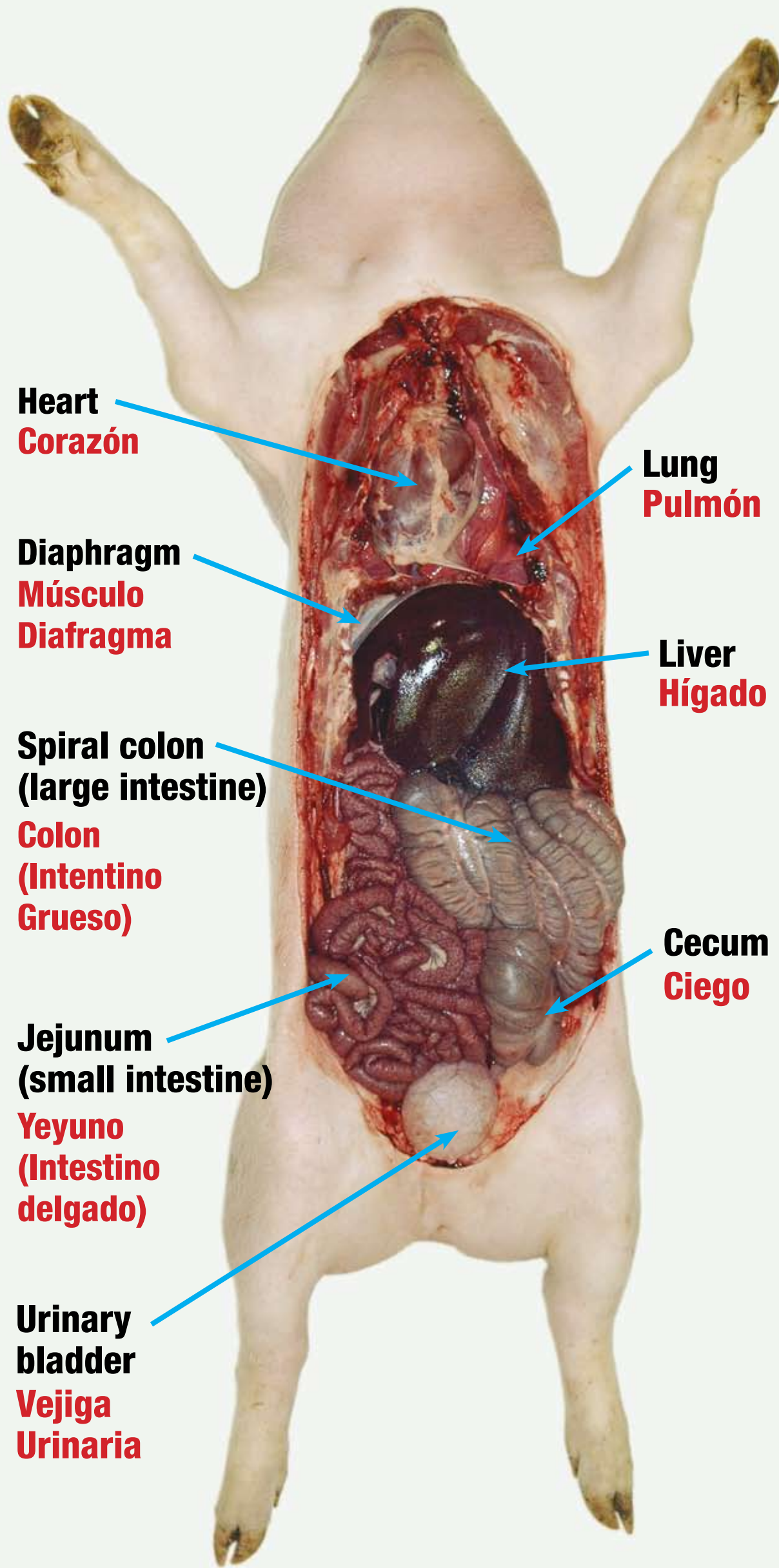

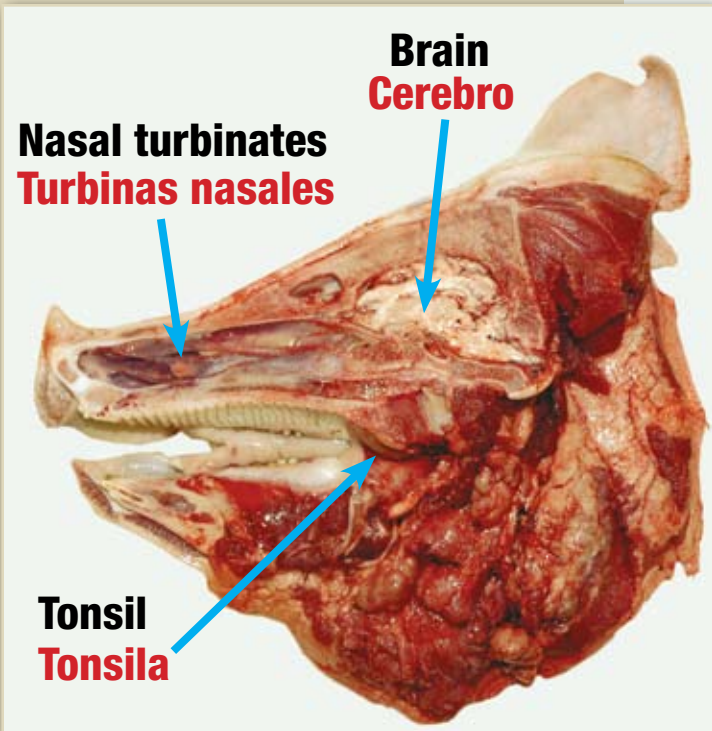

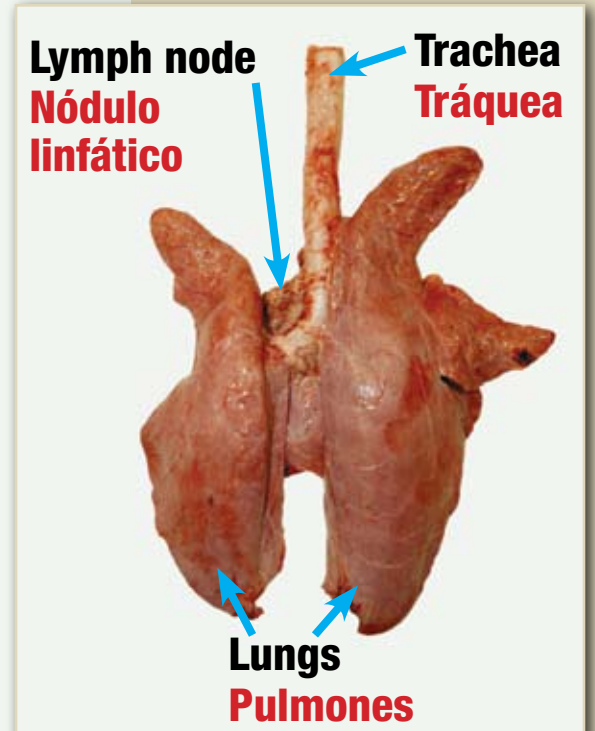

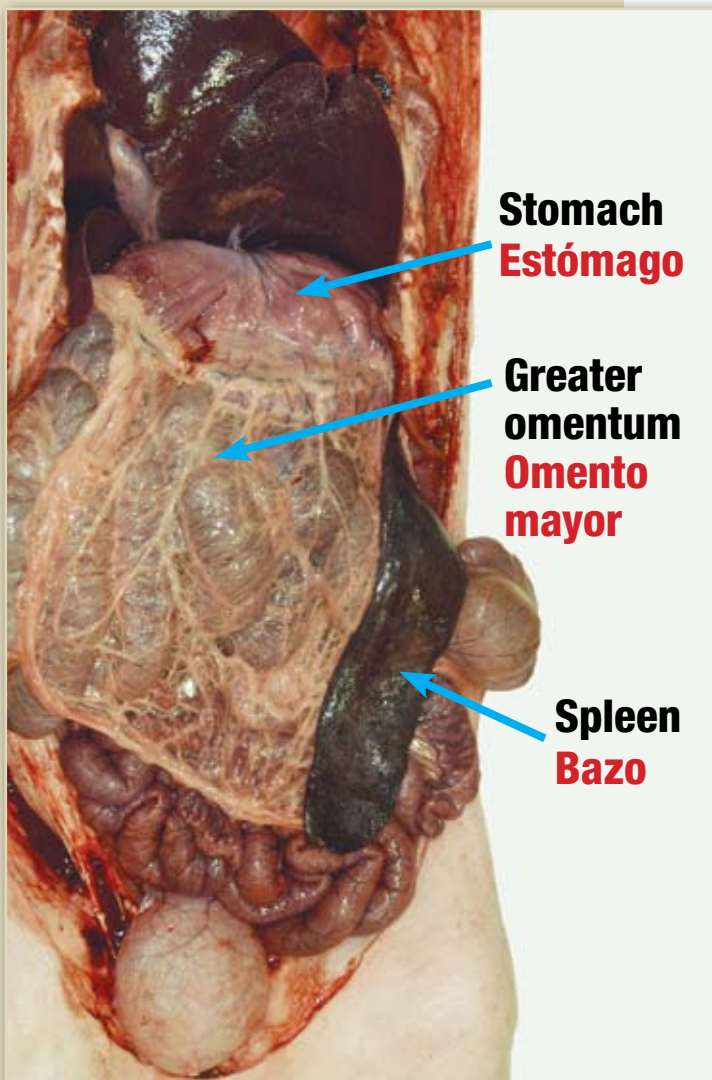

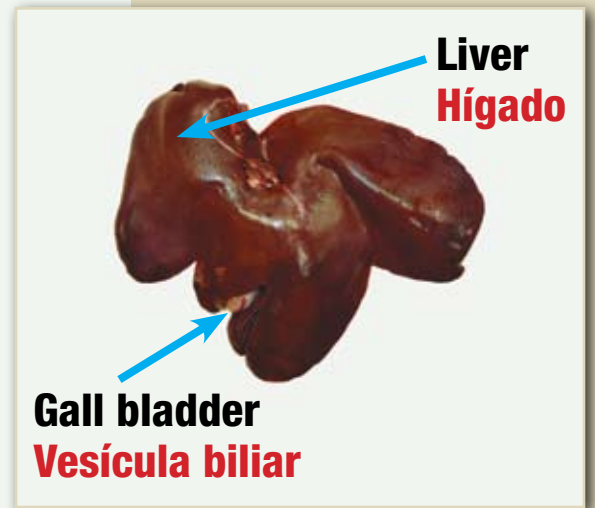

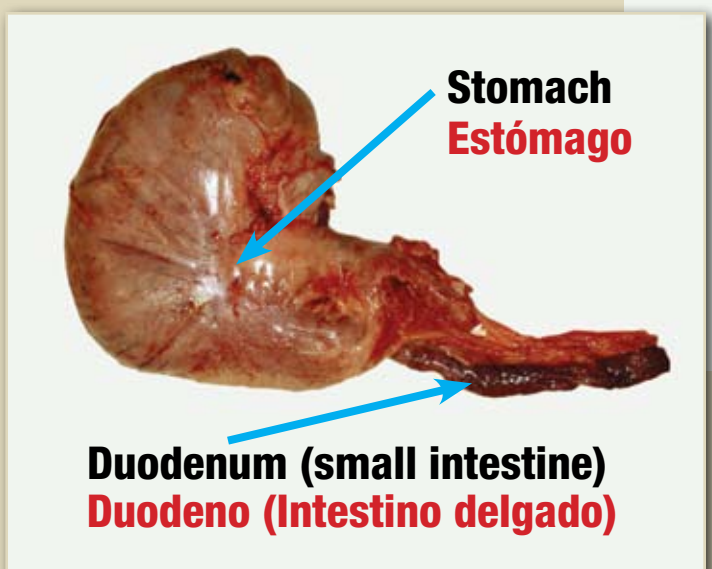

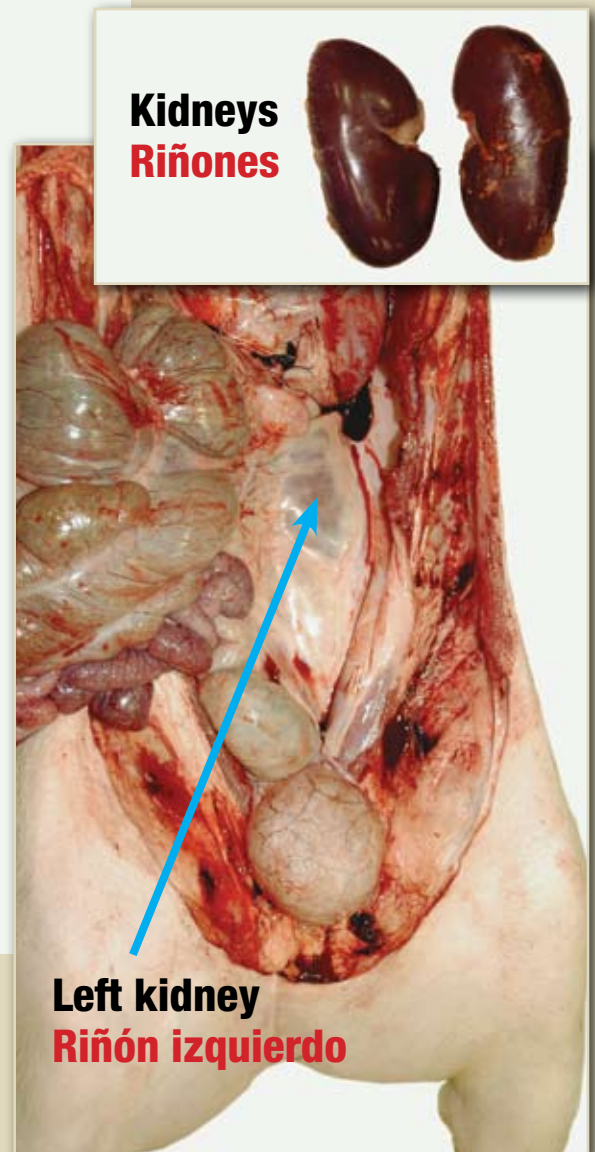

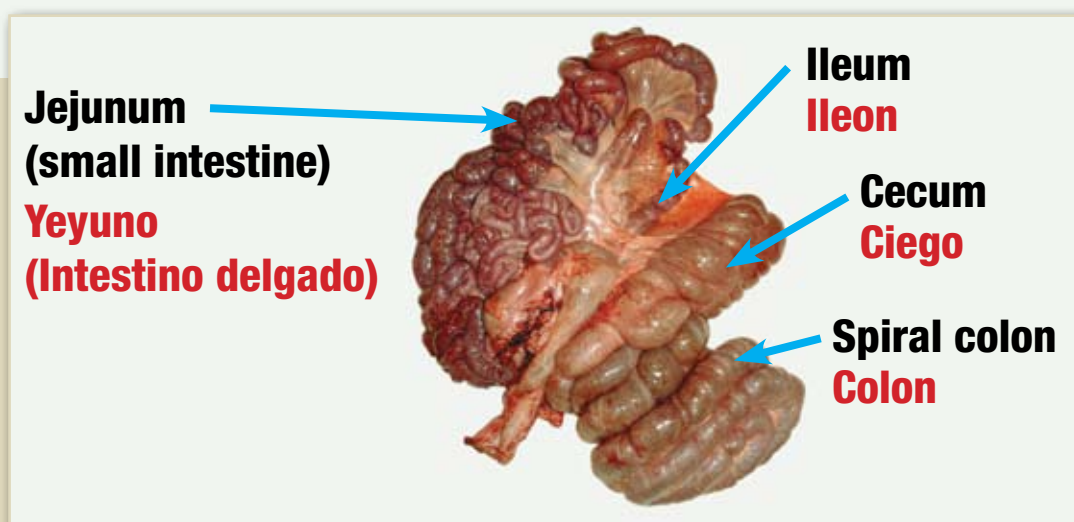

Photos taken at the Minnesota Veterinary Diagnostic Laboratory by Dennis Wolf.

The terms in red are Spanish
Los términos en rojo están en español